頭骨前面觀



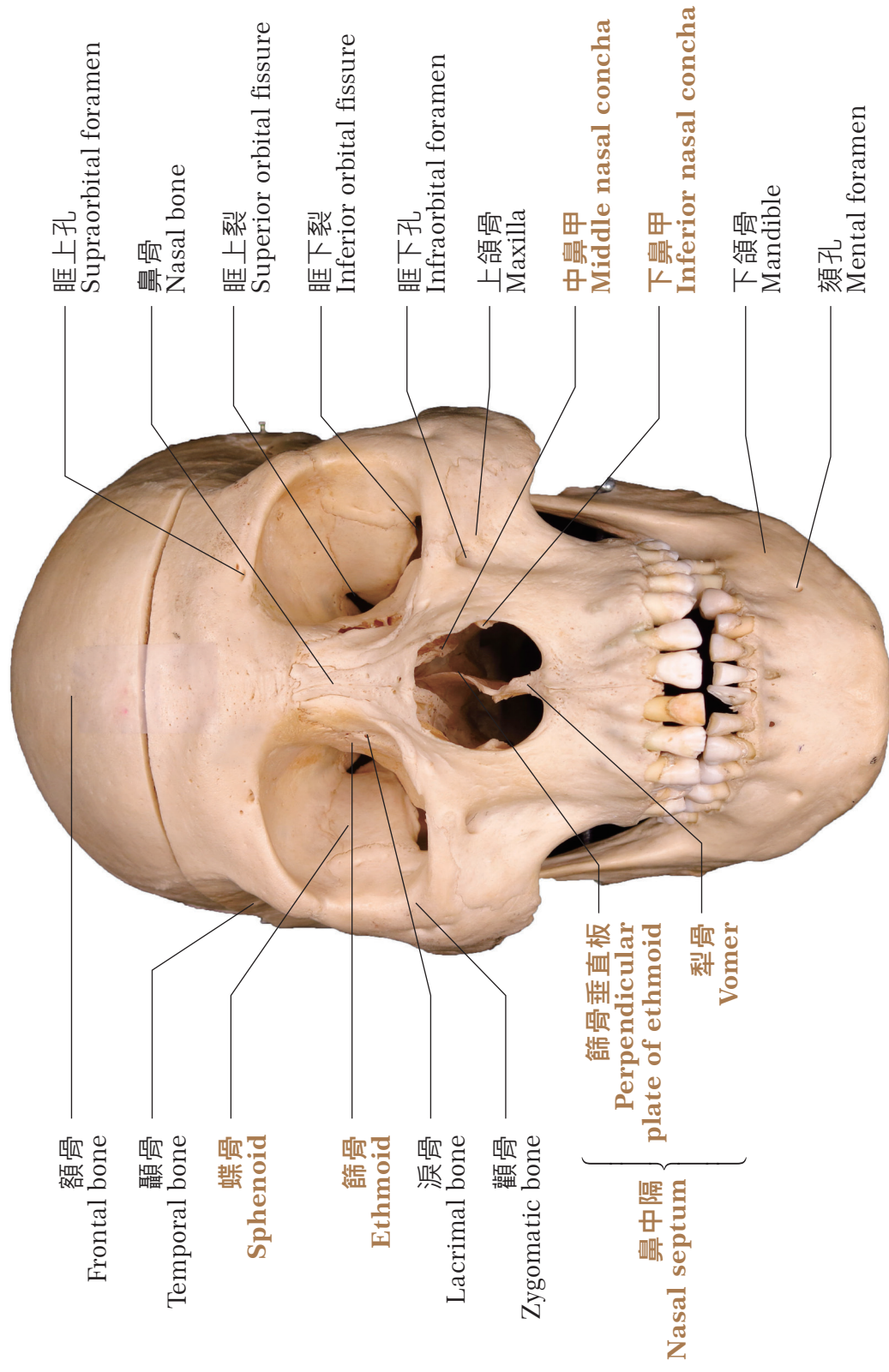

頭骨左側觀（頭蓋骨已移除）



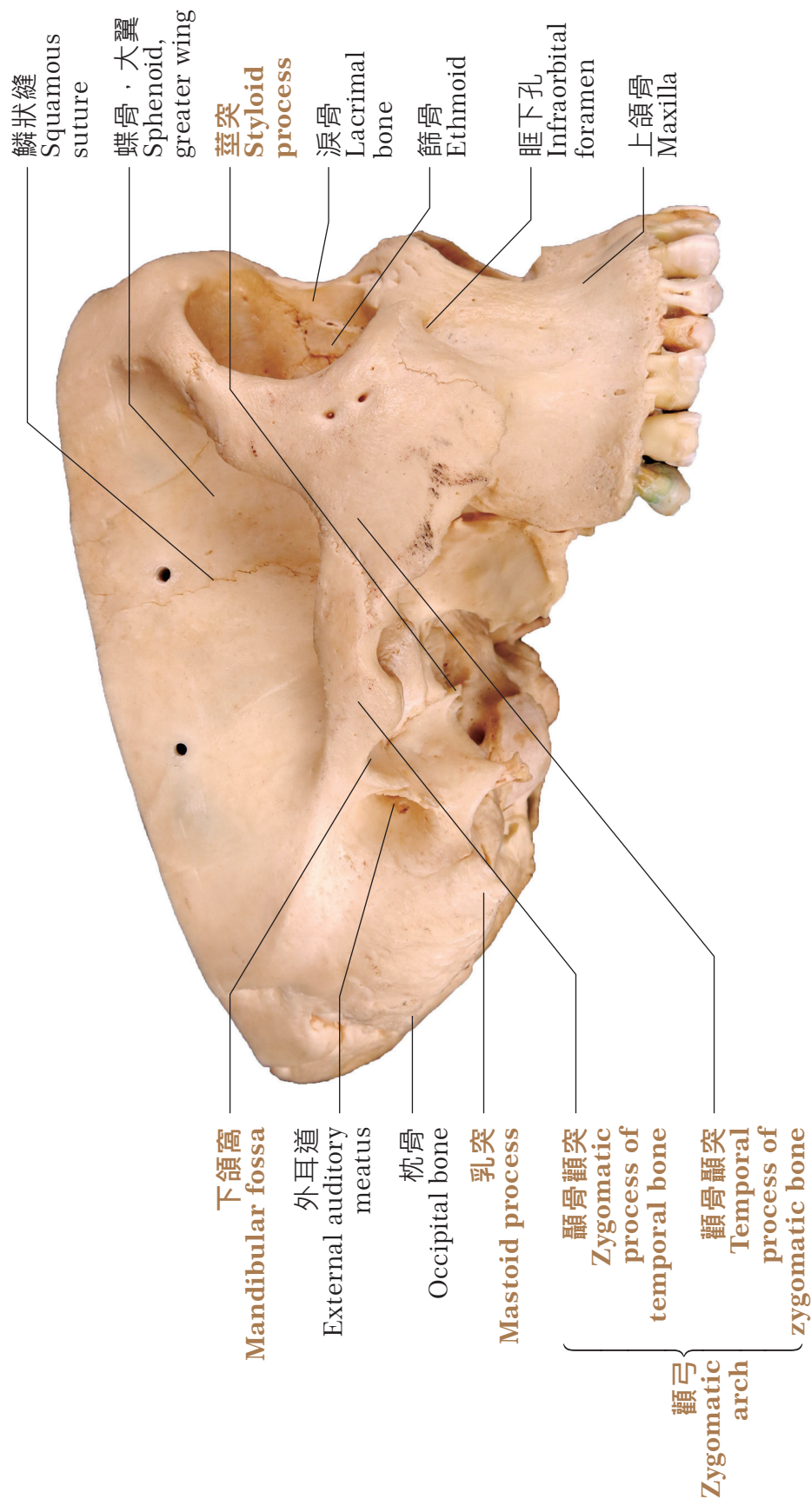

頭骨底面觀



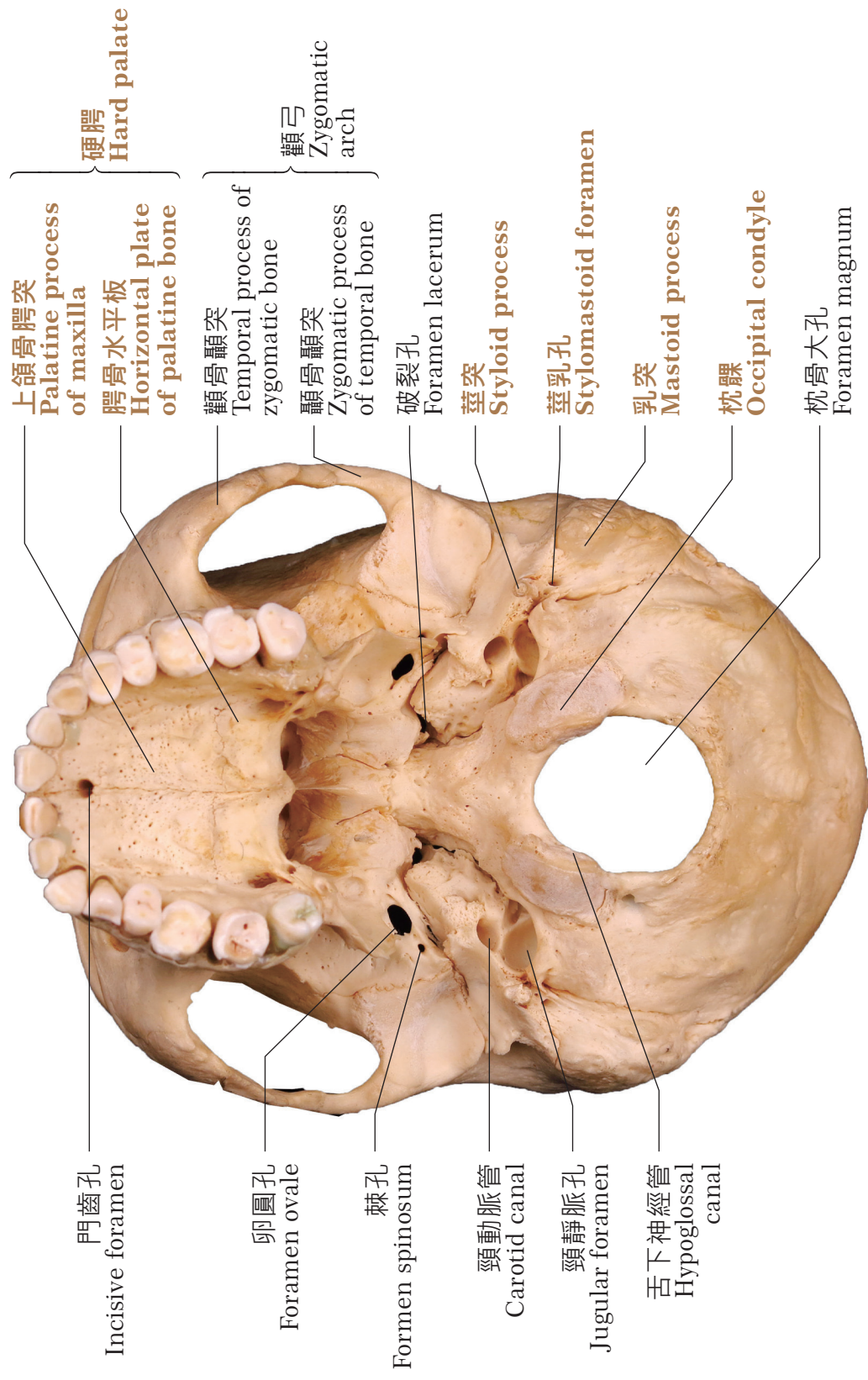

頭骨顱窩 (顱底內面觀)



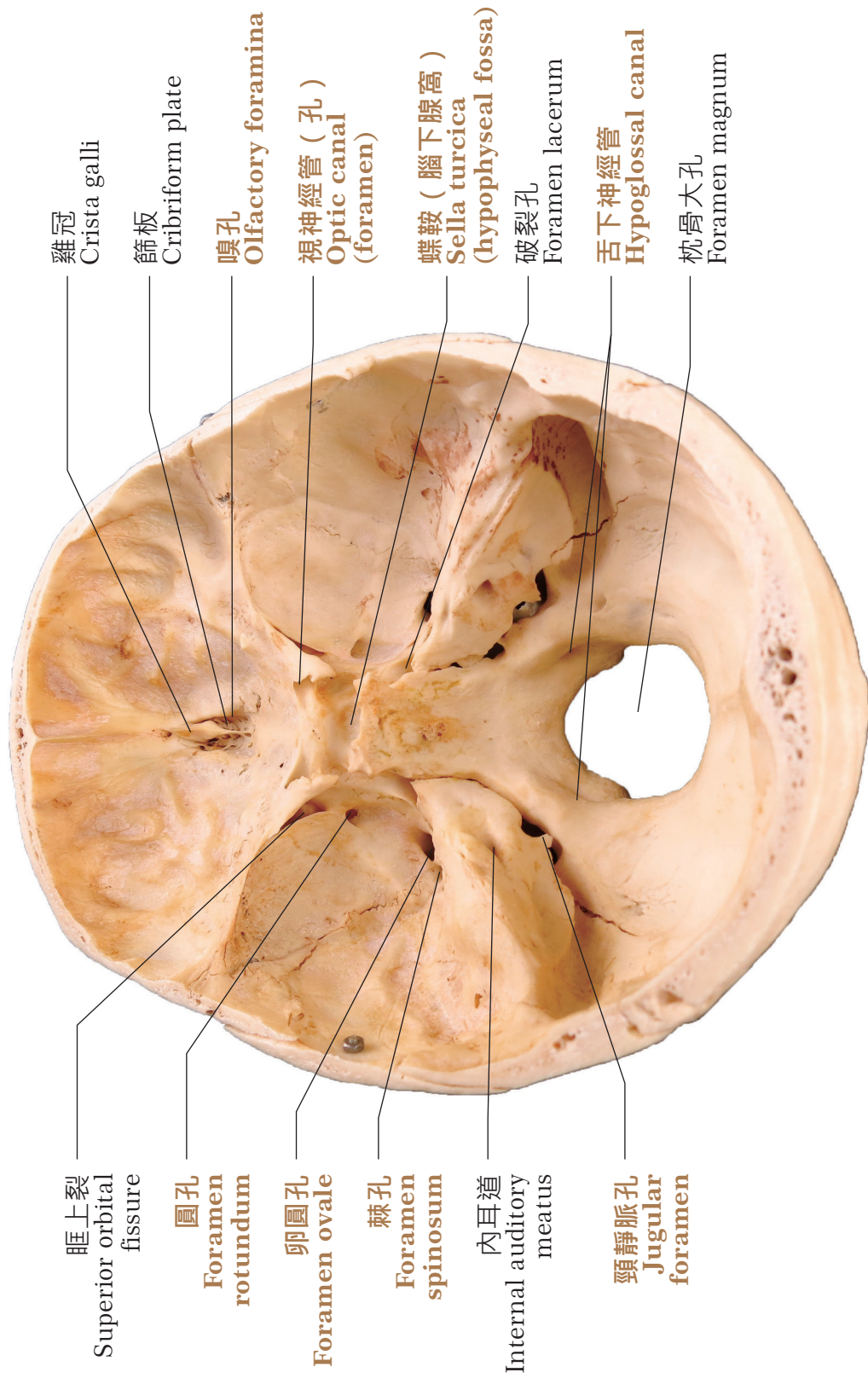

頭骨後面觀



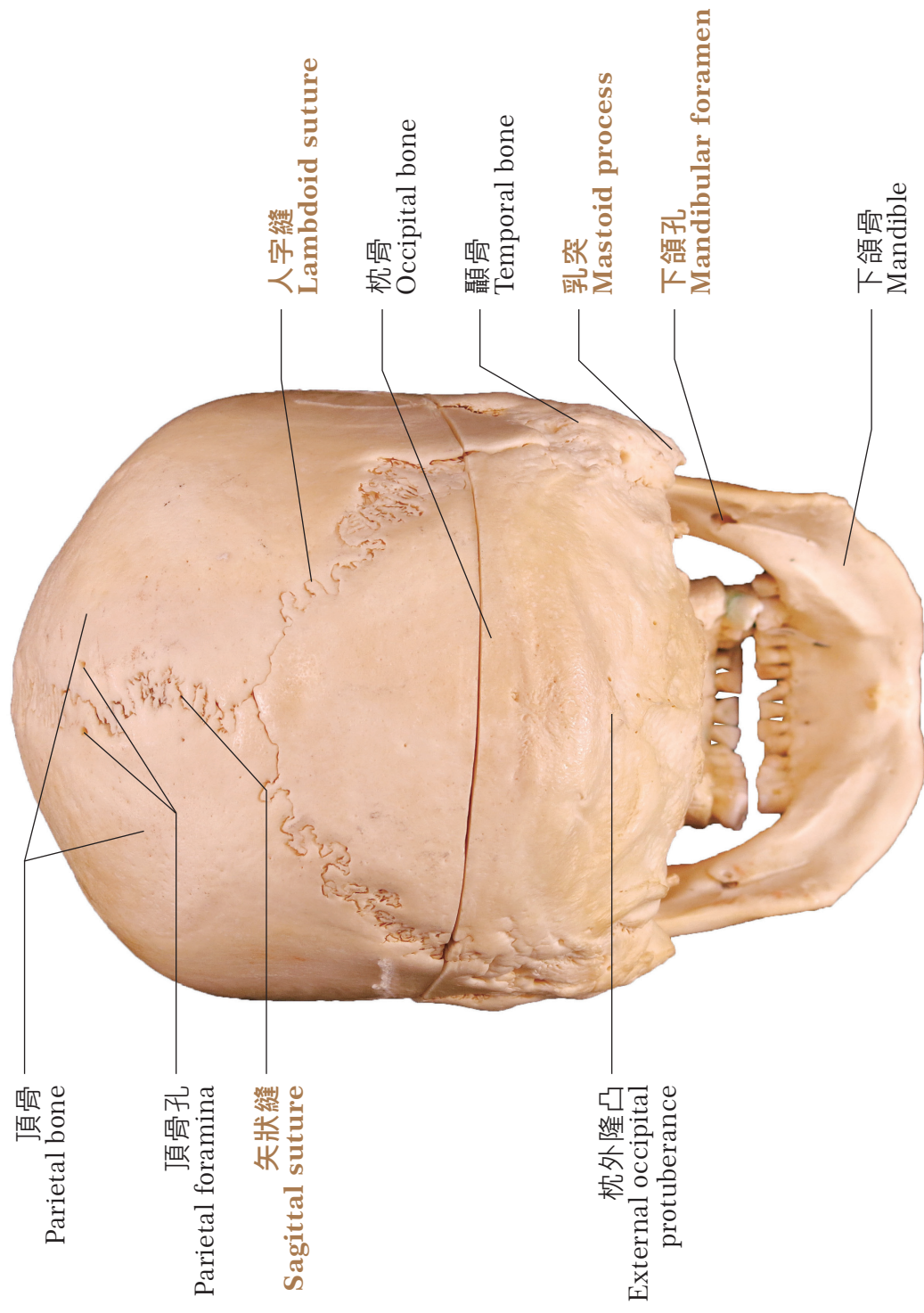

頭骨上面觀



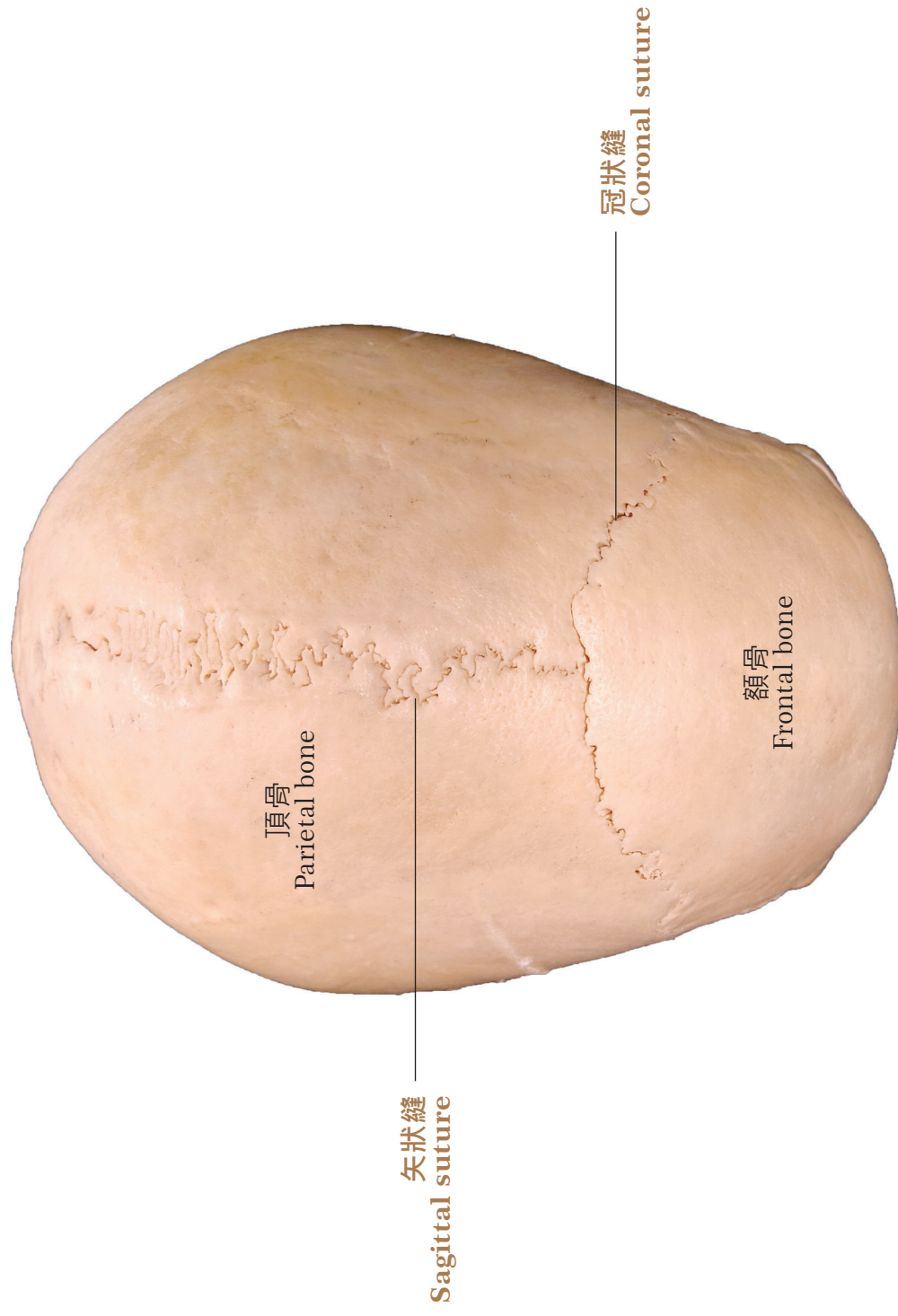

左眼眶前面觀

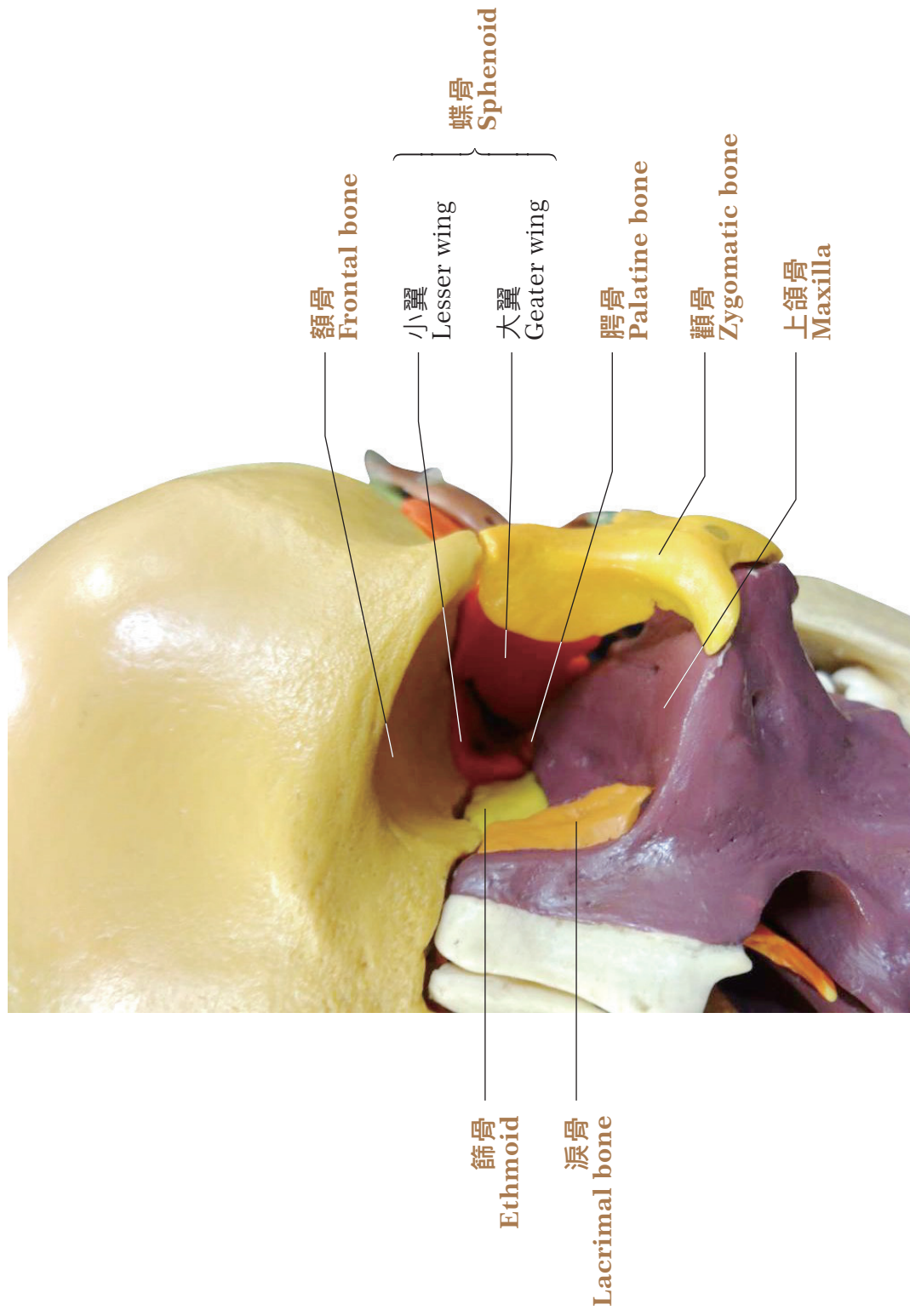

蝶骨

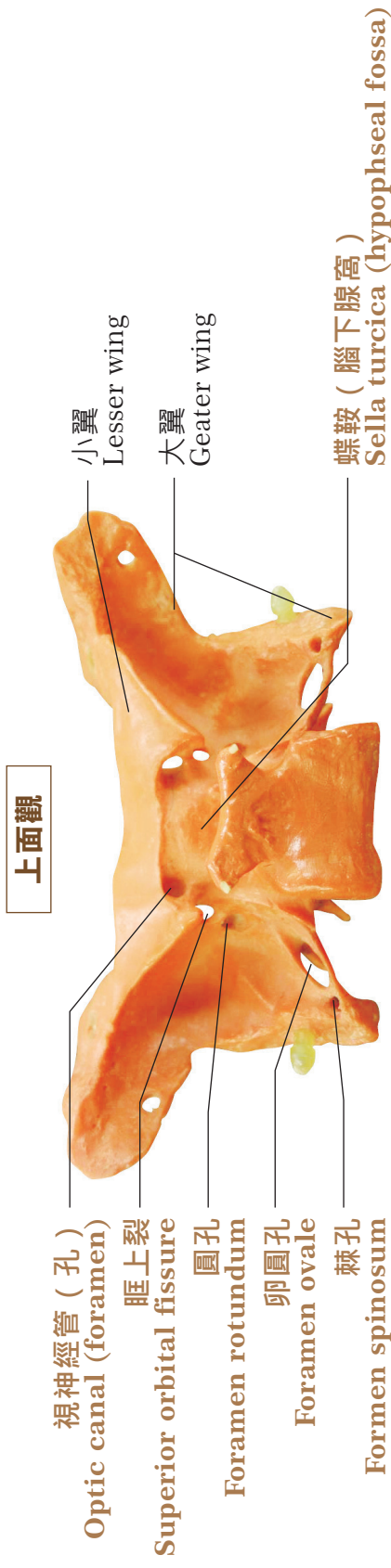

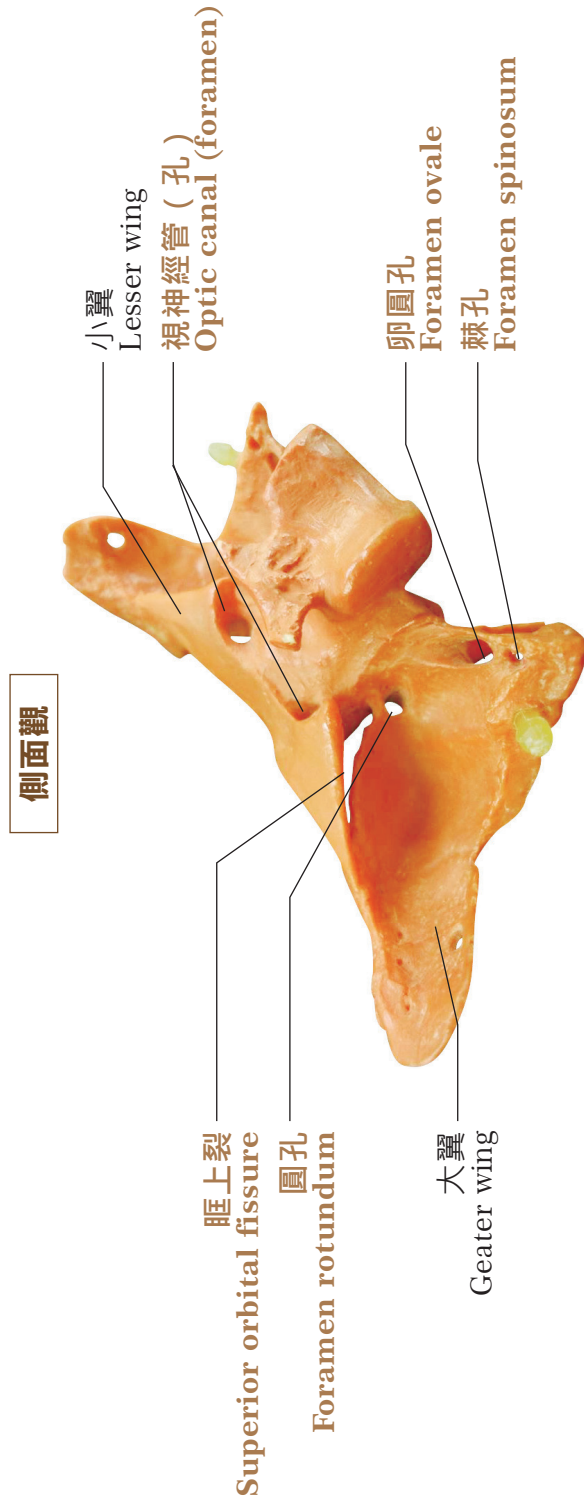

篩骨

上面觀



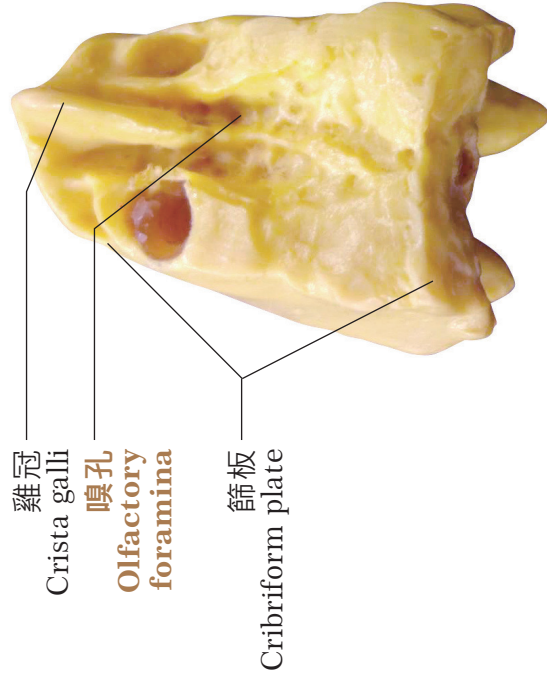

左側觀



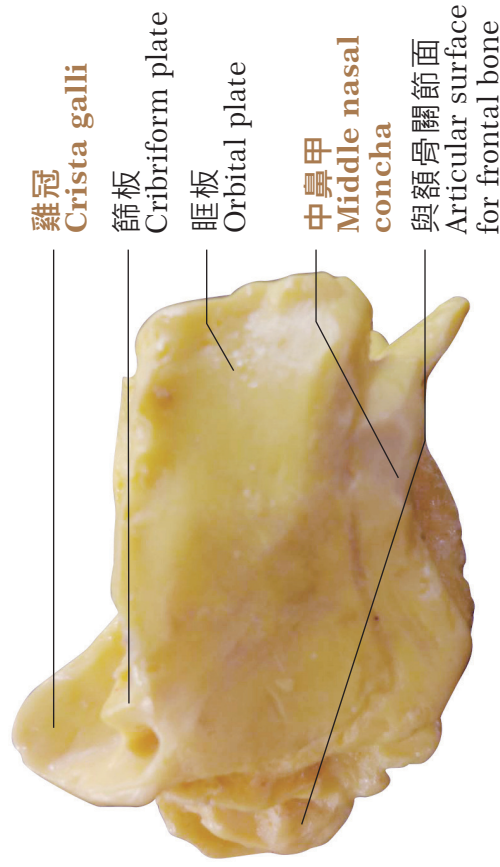

右顳骨外側觀

