

Report ID: 235350

Patient Name: TOKTAS NERGIZ

Age: 061Y

Gender: F

	Total Lung	Left Lung				Right Lung			
		Total	Lower	Middle	Upper	Total	Lower	Middle	Upper
<div></div> Normal	0.42	0.42	0.46	0.4	0.4	0.42	0.42	0.41	0.48
<div></div> Small Airway	0.5	0.5	0.48	0.51	0.52	0.5	0.49	0.51	0.46
<div></div> Low Attenuation	0.08	0.08	0.07	0.09	0.09	0.08	0.09	0.08	0.06

Volumes (Litres)	Total	Left	Right
Expirium	7.37	3.43	3.94
Inspirium	8.53	3.9	4.63

Total Distribution

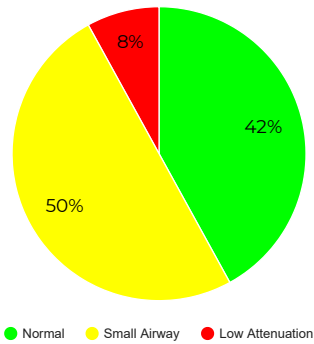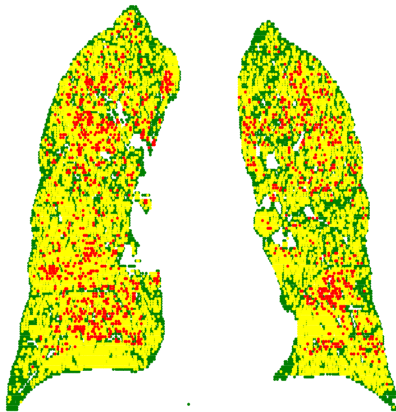

Coronal Slice - 240/512

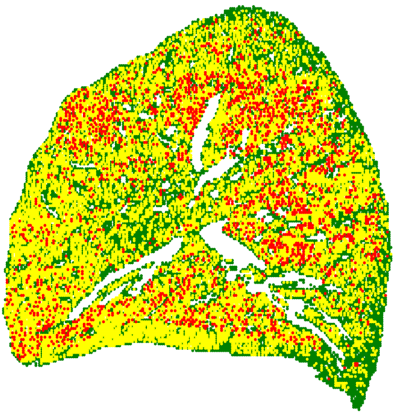

Sagittal Slice - 200/512

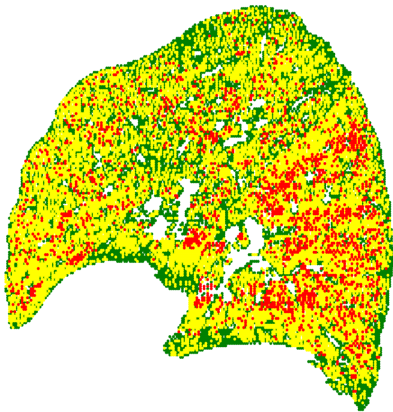

Sagittal Slice - 320/512

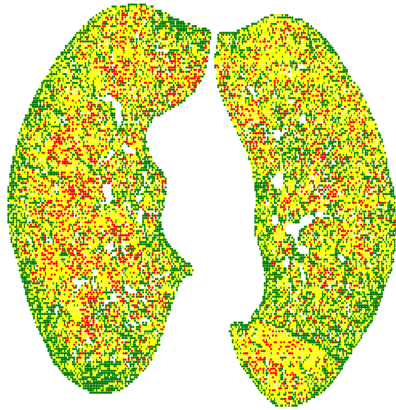

Axial Slice - 80/255

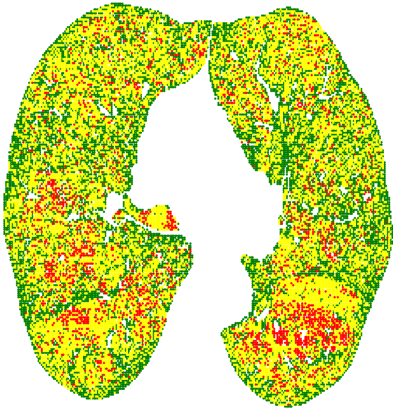

Axial Slice - 100/255

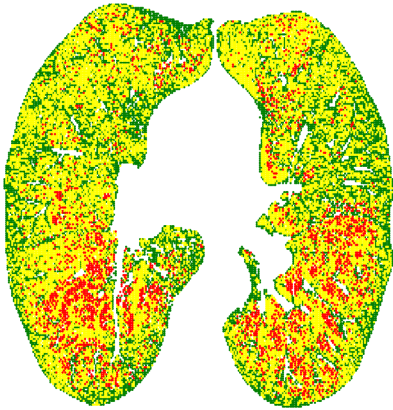

Axial Slice - 120/255