

axial/transverse

横断位

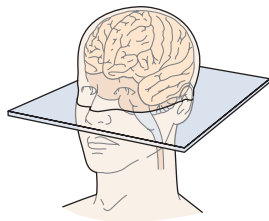

coronal/frontal

冠状位

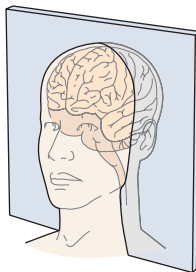

sagittal

矢状位

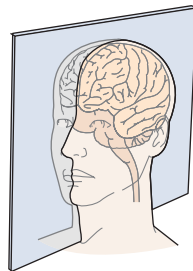

neurological view

A

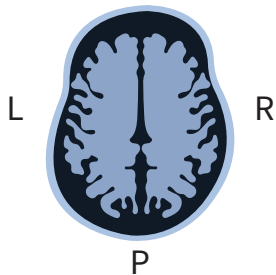

S

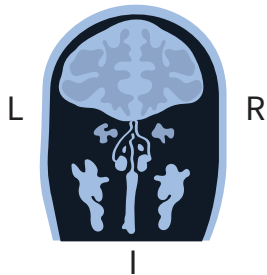

S

