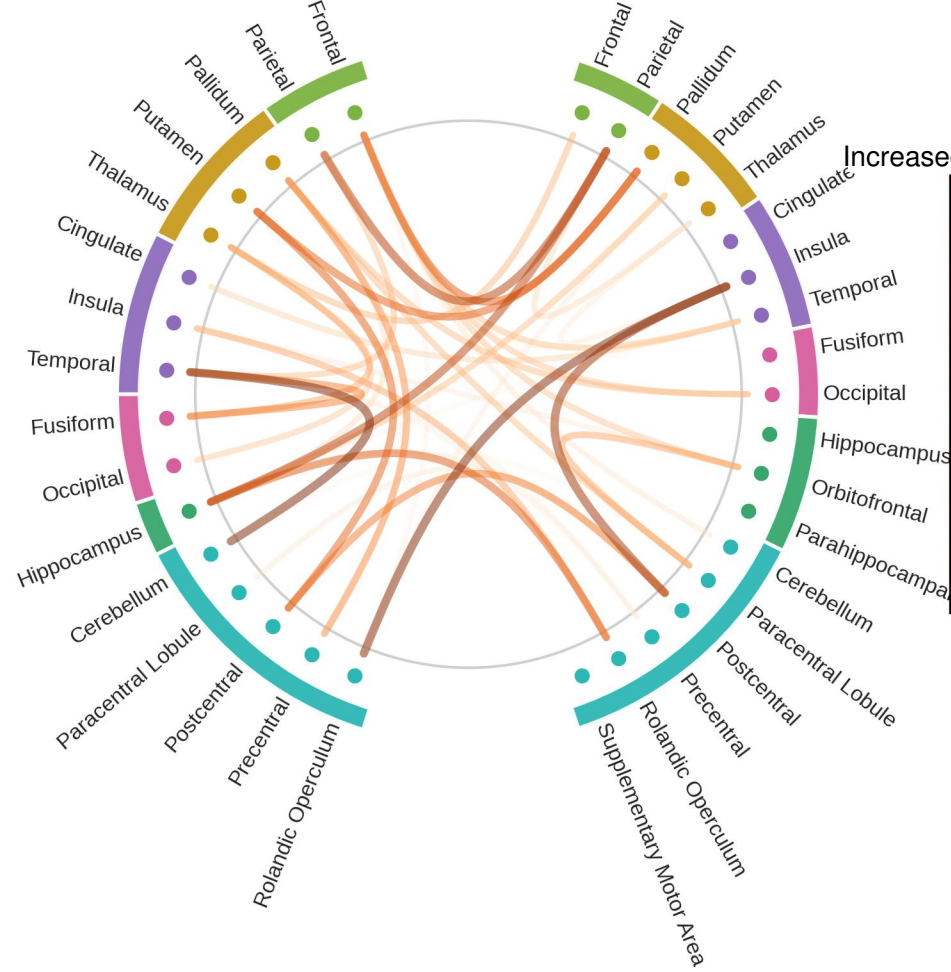
Increased connectivity



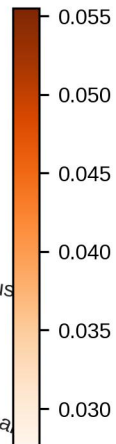

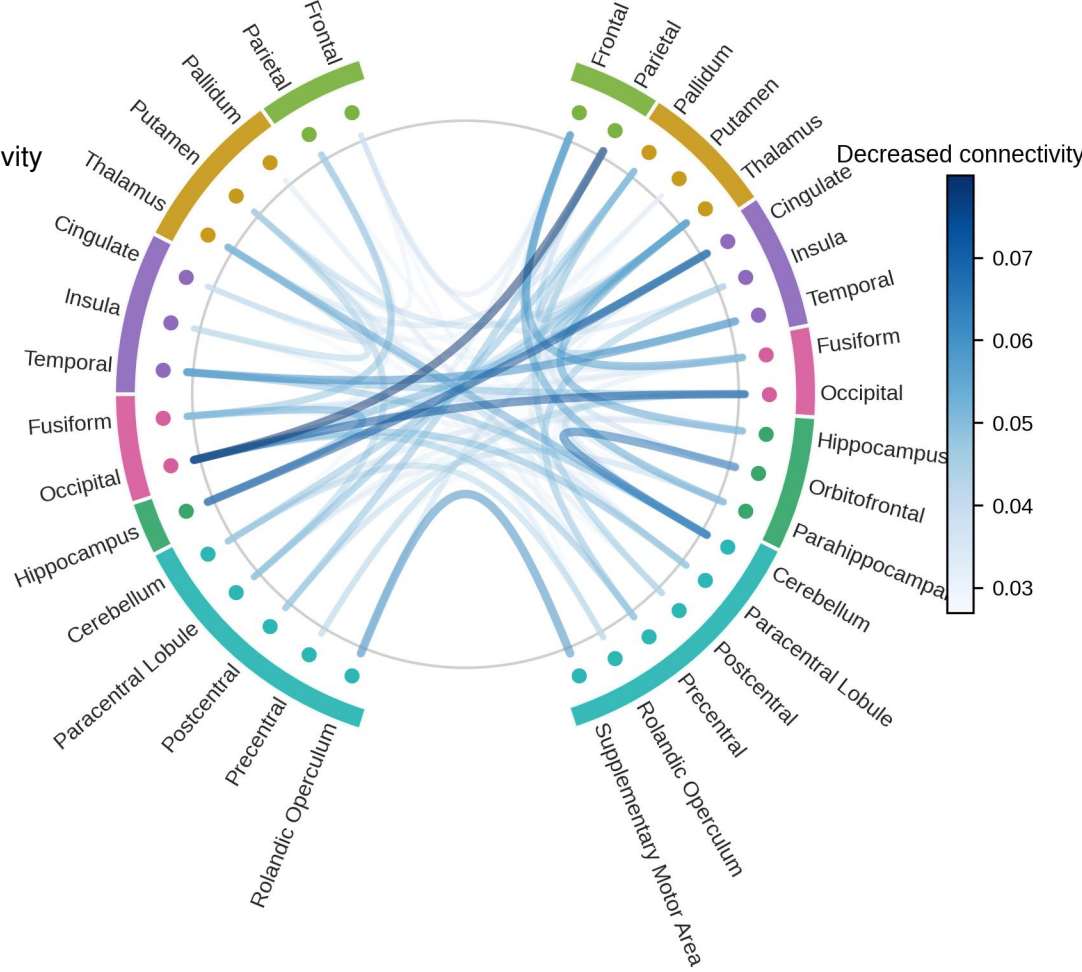

Decreased connectivity



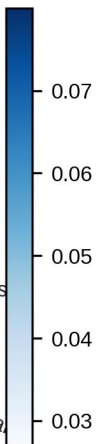

Frontal-Parietal   Subcortical   Cingulate-Temporal   Visual   Limbic-Olfactory   Somatomotor/Cerebellar