Axial projection



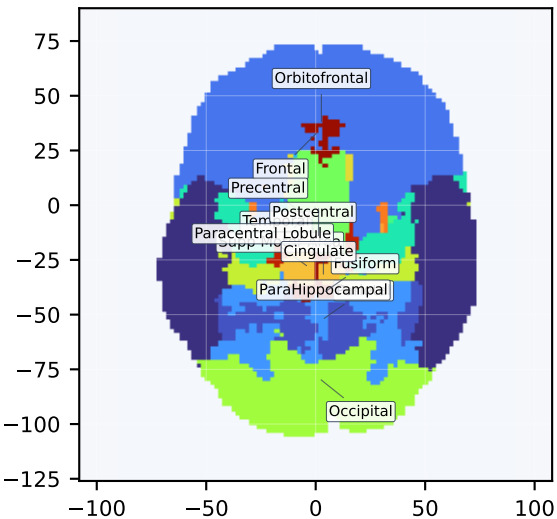

Coronal projection



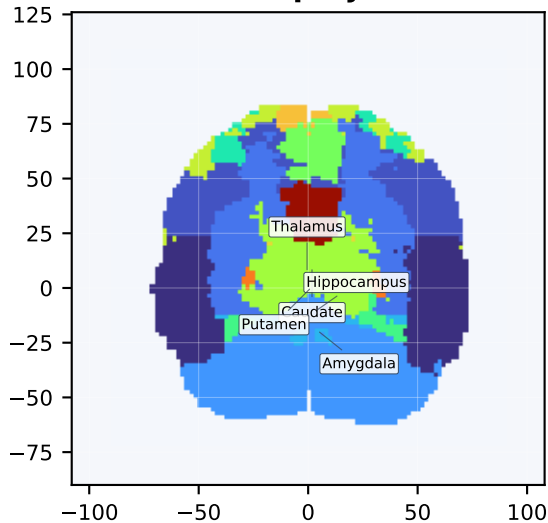

Sagittal projection



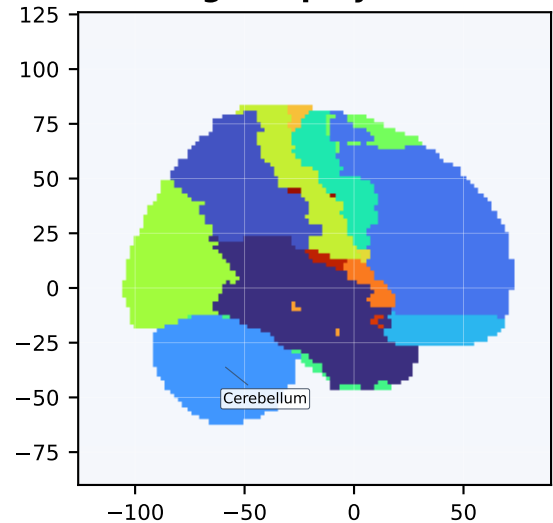

Temporal
Parietal
Frontal

Cerebellum
OFC
Parahipp.

Precentral
Fusiform
Supp. motor

Occipital
Postcentral
Caudate

Paracentral
Hippocampus
Putamen

Amygdala
Thalamus
Cingulate