Axial projection



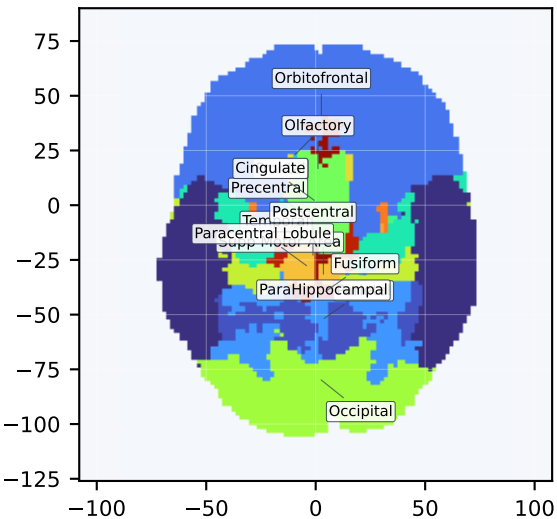

Coronal projection



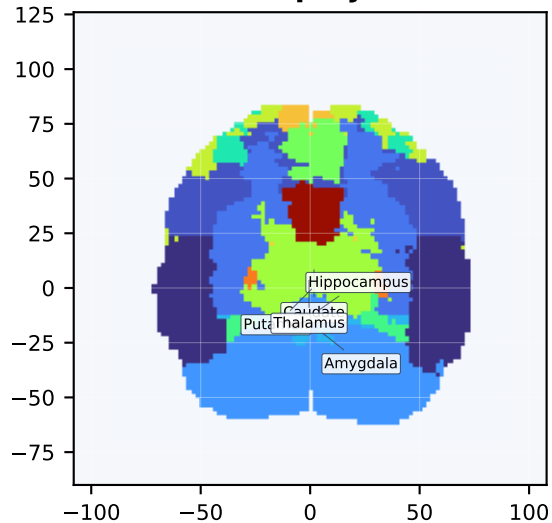

Sagittal projection



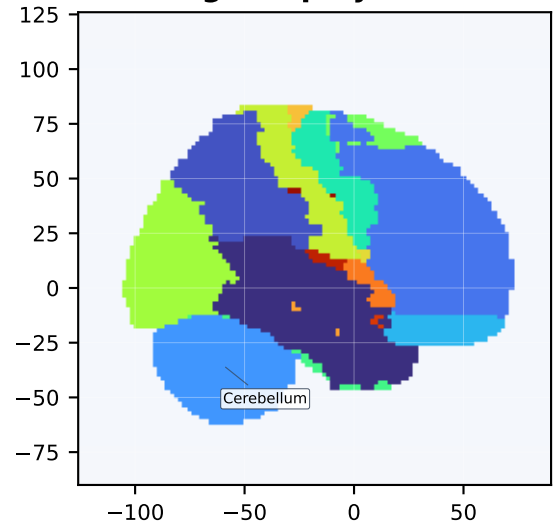

Temporal
Parietal
Frontal
Cerebellum

OFC
Parahipp.
Precentral
Fusiform

Supp. motor
Occipital
Postcentral
Caudate

Paracentral
Hippocampus
Putamen
Amygdala

Olfactory
Thalamus
Cingulate