Axial projection



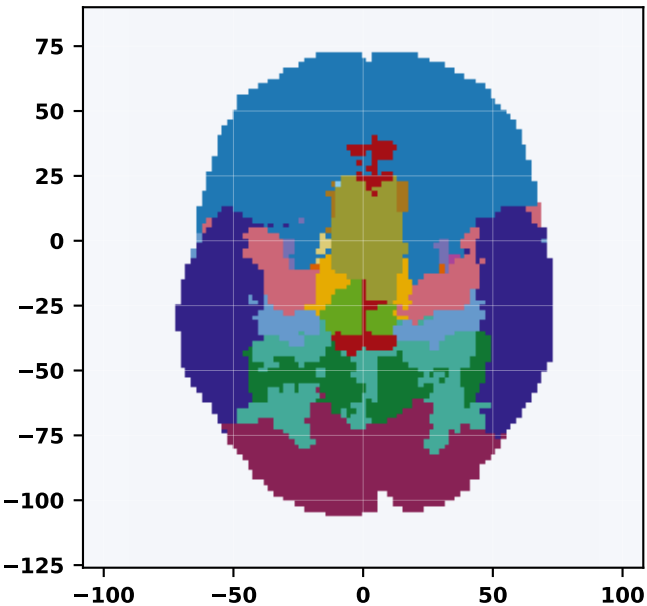

Temporal	Orbitofrontal
Parietal	Parahippocampal
Frontal	Precentral
Cerebellum	Fusiform

Coronal projection



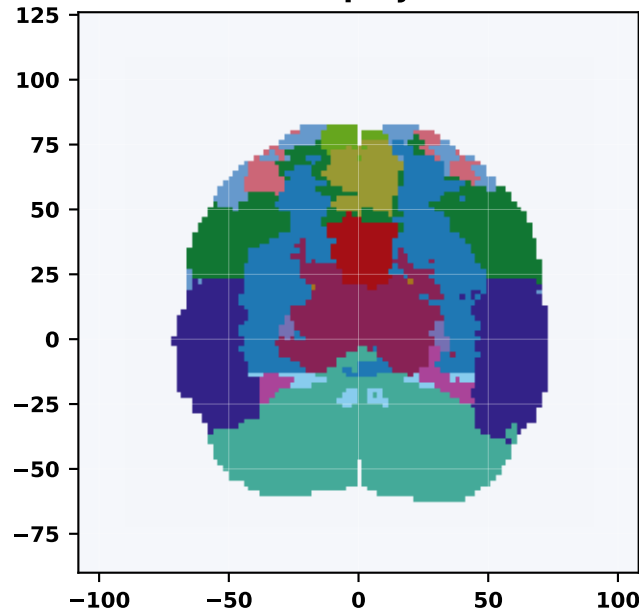

Supplementary Motor Area	Paracentral Lobule
Occipital	Hippocampus
Postcentral	Putamen
Caudate	Amygdala

Sagittal projection



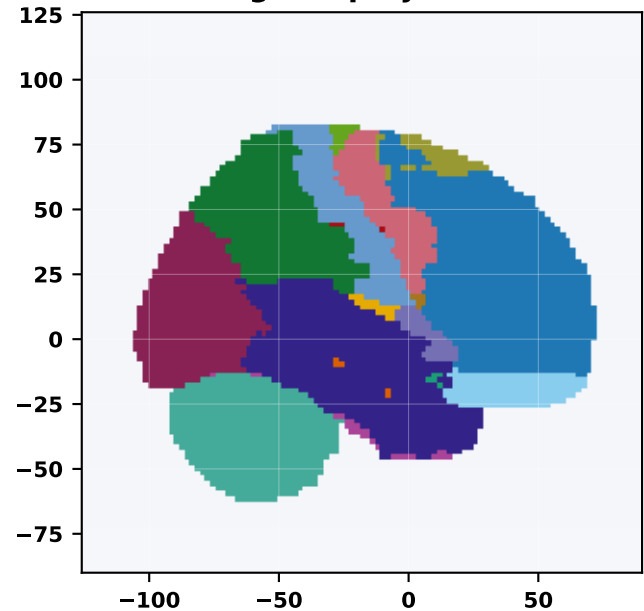

Olfactory
Thalamus
Cingulate