



OCR Demonstration Readout

Generated June 19, 2026 at 04:25 PM — each panel shows the source image alongside extracted text, verified for accuracy on handwritten and mixed print/handwriting samples.

Figure 1 — Lesion area calculations (handwritten)

Type: Handwritten math / clinical notes

Source image	OCR readout
	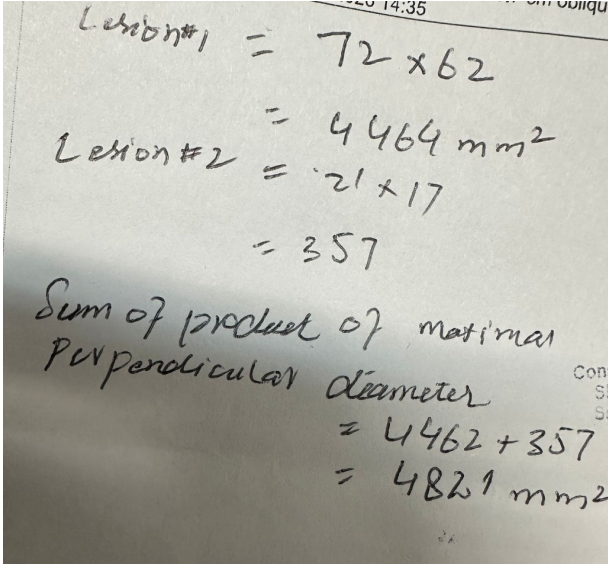 Lesion #1 = 72 x 62 = 4464 mm² Lesion #2 = 21 x 17 = 357 Sum of product of maximal perpendicular diameter = 4462 + 357 = 4821 mm²

Figure 2 — Clinical findings table (handwritten)

Type: Handwritten grid notes

Source image	OCR readout				
	 <table><tr><td>Mild left basal congestion</td><td>non-significant</td></tr><tr><td>Diastolic murmur</td><td>non-significant</td></tr></table>	Mild left basal congestion	non-significant	Diastolic murmur	non-significant
Mild left basal congestion	non-significant				
Diastolic murmur	non-significant				

Figure 3 — Vital signs form (printed + handwritten)

Type: Mixed print / handwriting

Source image

Vital Signs	Result	Unit
Systolic Blood Pressure	118	mmHg
Diastolic Blood Pressure	74	mmHg
Pulse	92	Beats/min (bpm)
Respiratory rate	19	Breaths/m
Axillary Temperature	37	°C

OCR readout

Vital Signs	Result	Unit
Systolic Blood Pressure	118	mmHg
Diastolic Blood Pressure	74	mmHg
Pulse	92	Beats/min (bpm)
Respiratory rate	19	Breaths/m
Axillary Temperature	37	°C

Figure 4 — Medication dosage form (printed + handwritten)

Type: Checkbox form + cursive handwriting

Source image	OCR readout										
	 <table><tr><td>■</td><td>Other:</td></tr><tr><td>■</td><td>25 mg 45.4mg</td></tr><tr><td>■</td><td>50 mg Pheniramine</td></tr><tr><td>■</td><td>Other: maleate</td></tr><tr><td>■</td><td>10 mg</td></tr></table>	■	Other:	■	25 mg 45.4mg	■	50 mg Pheniramine	■	Other: maleate	■	10 mg
■	Other:										
■	25 mg 45.4mg										
■	50 mg Pheniramine										
■	Other: maleate										
■	10 mg										