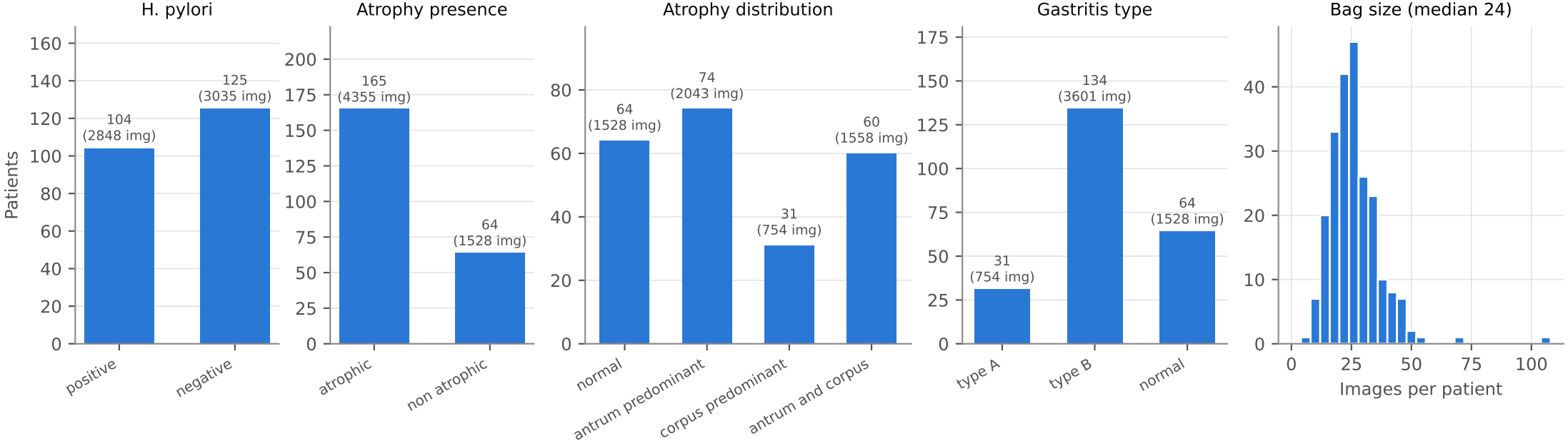
H. pylori
Patients
104
(2848 img)
125
(3035 img)
positive
negative
Atrophy presence
165
(4355 img)
64
(1528 img)
atrophic
non atrophic
Atrophy distribution
64
(1528 img)
74
(2043 img)
31
(754 img)
60
(1558 img)
normal
antrum predominant
corpus predominant
antrum and corpus
Gastritis type
31
(754 img)
134
(3601 img)
64
(1528 img)
type A
type B
normal
Bag size (median 24)
Images per patient